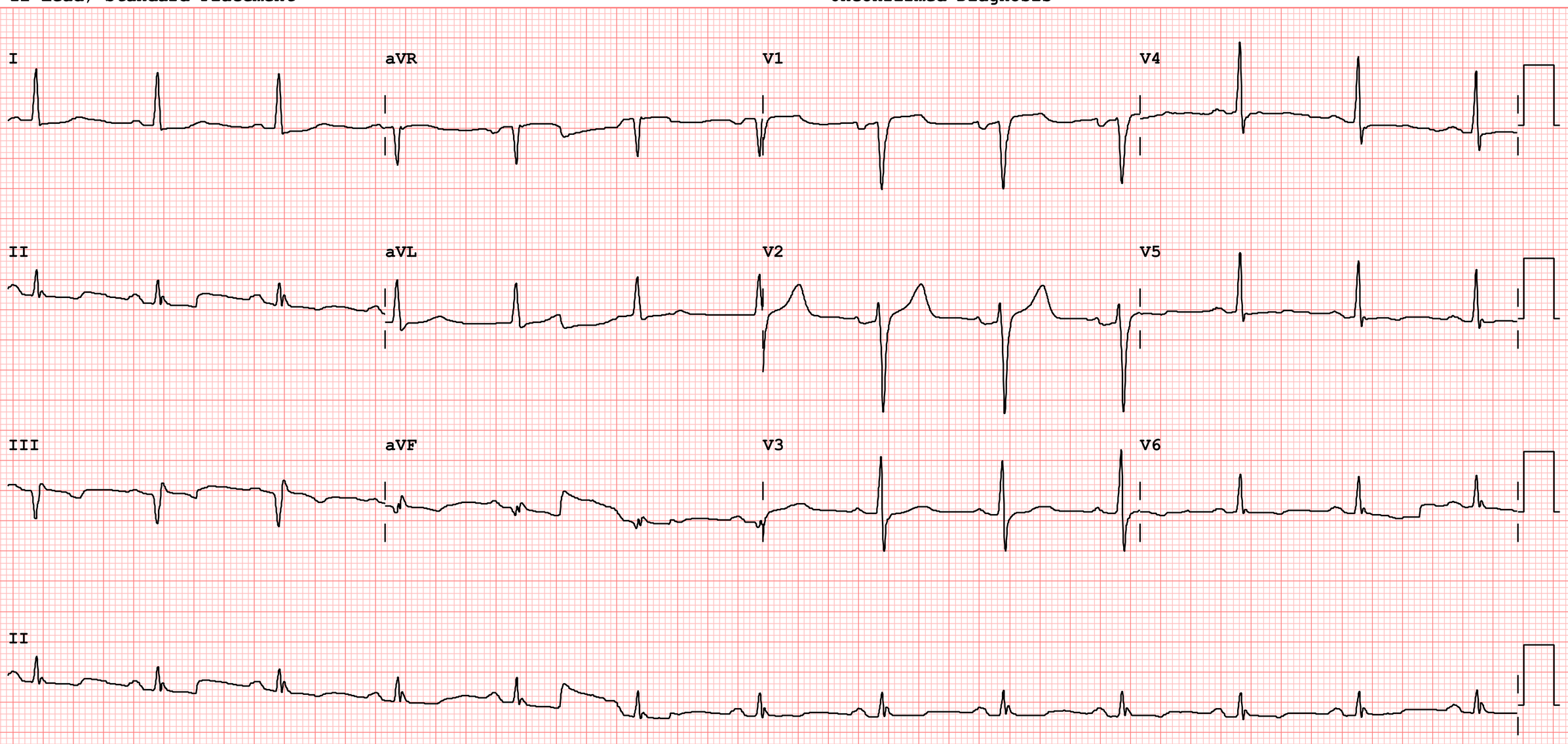
CHERUKU SRINIVAS 31/01/2024 18:03:27

50 Years Male SRINIVASA HEART CENTRE,HNK,WGL.

Rate	76	. SINUS RHYTHM.....normal P axis, V-rate 50- 99
RR	789	. PROBABLE LEFT ATRIAL ENLARGEMENT.....P >50mS, <-0.10mV V1
PR	165	. INFERIOR INFARCT, AGE INDETERMINATE.....Q>35mS, T neg, II III aVF
QRSD	113	. BORDERLINE ST ELEVATION, ANTERIOR LEADS.....ST >0.15mV in V1-V4
QT	401	. BASELINE WANDER IN LEAD(S) II,III,aVF,V5
QTcB	451	
QTcF	434	
--AXIS--		
P	56	
QRS	3	
T	-23	

- ABNORMAL ECG -

12 Lead; Standard Placement Unconfirmed Diagnosis



Device: Speed: 25 mm/sec Limb: 10 mm/mV Chest: 10.0 mm/mV F 60~ 0.15-150 Hz 100B CL P?